Vertèbres.

Vertèbre dorsale vue d'en haut



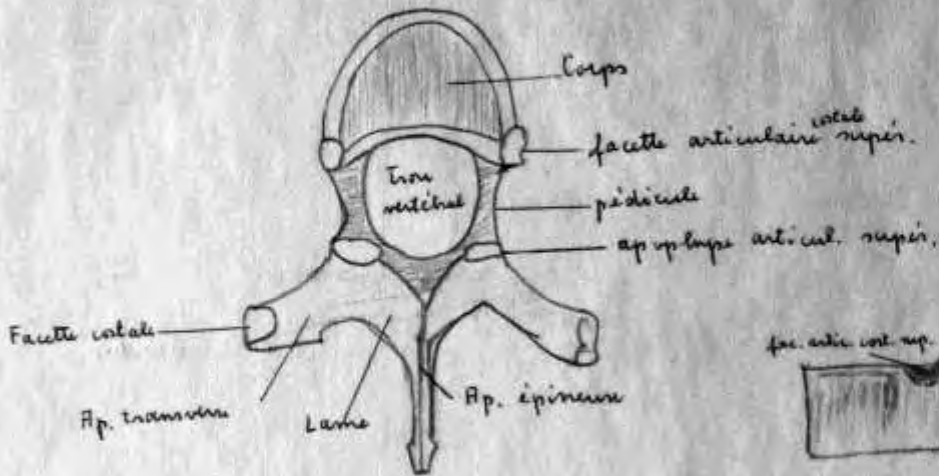

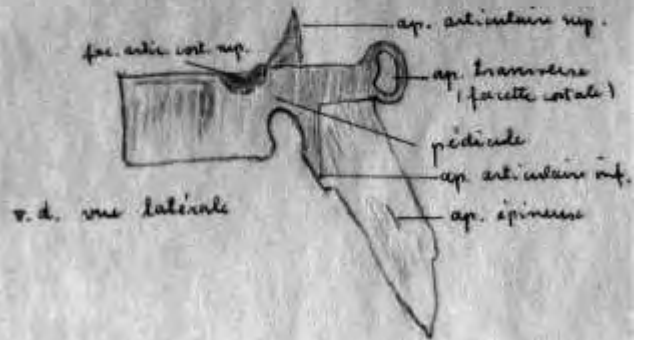

Vertèbre cervicale, face sup.



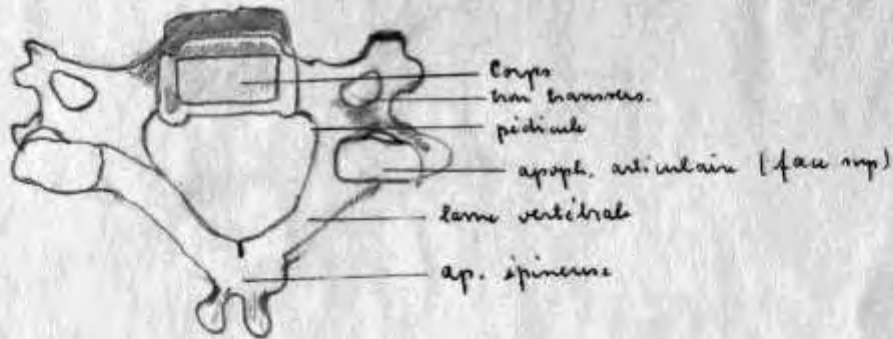

Vertèbre lombaire, vue d'en haut



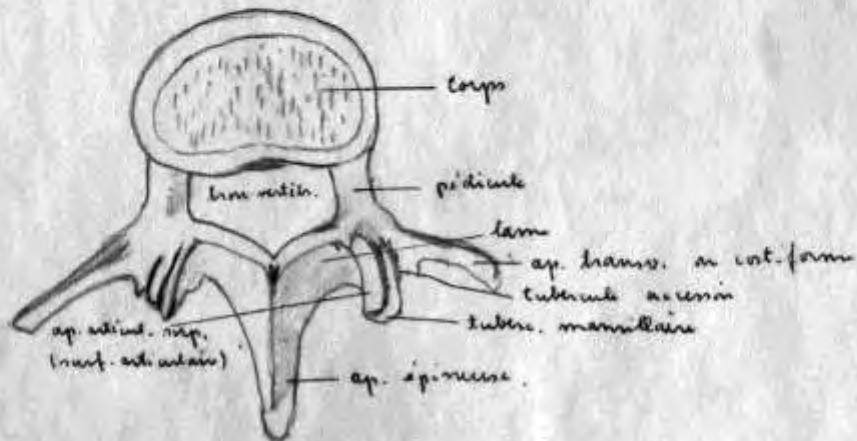

Vertèbre lombaire, vue latérale



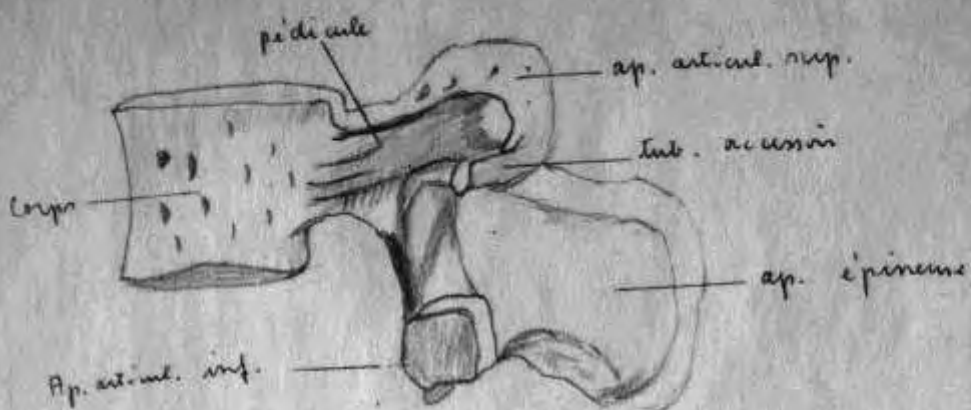

Sacrum et coccyx, face ant.



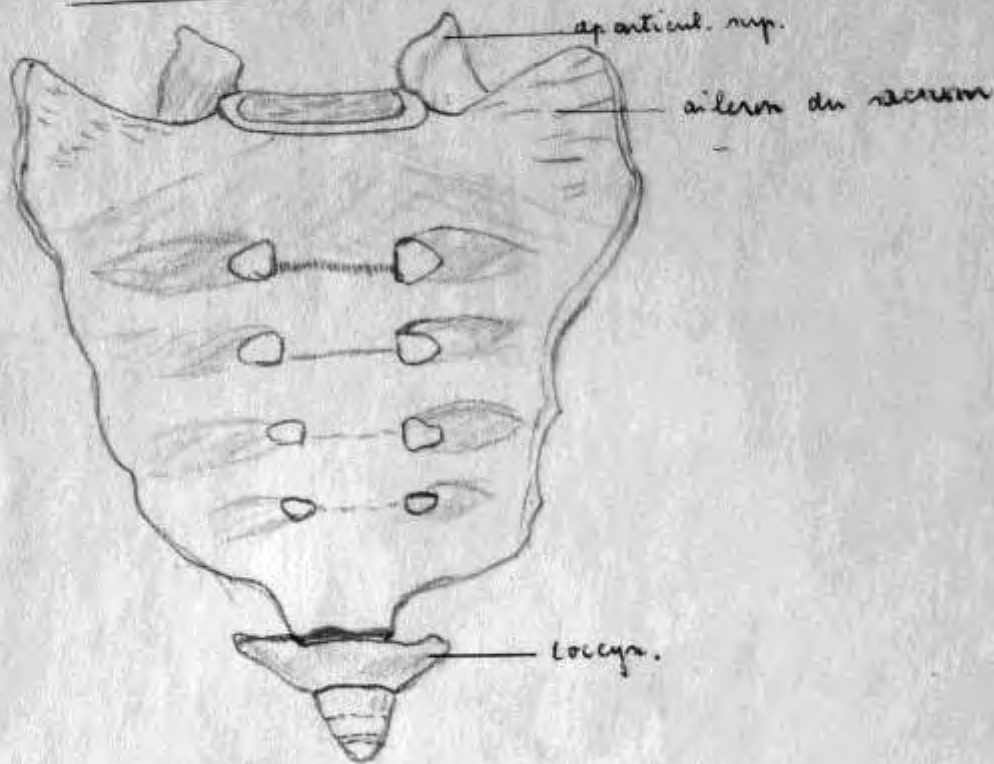

Omo-plat.



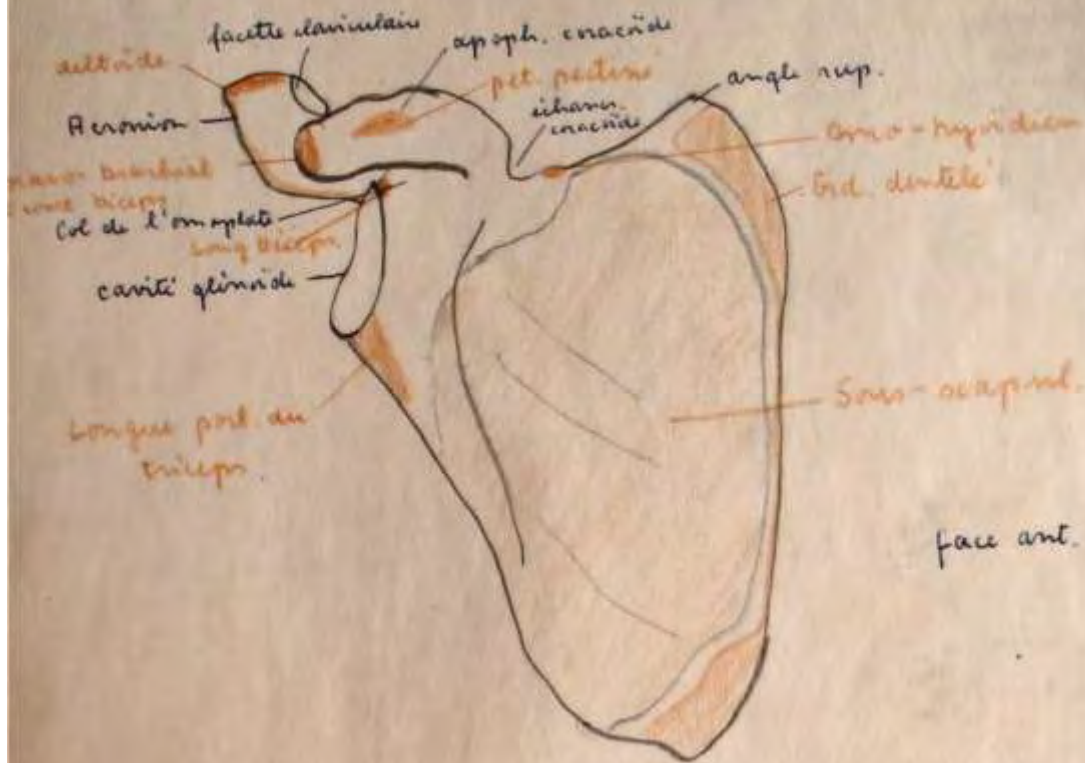

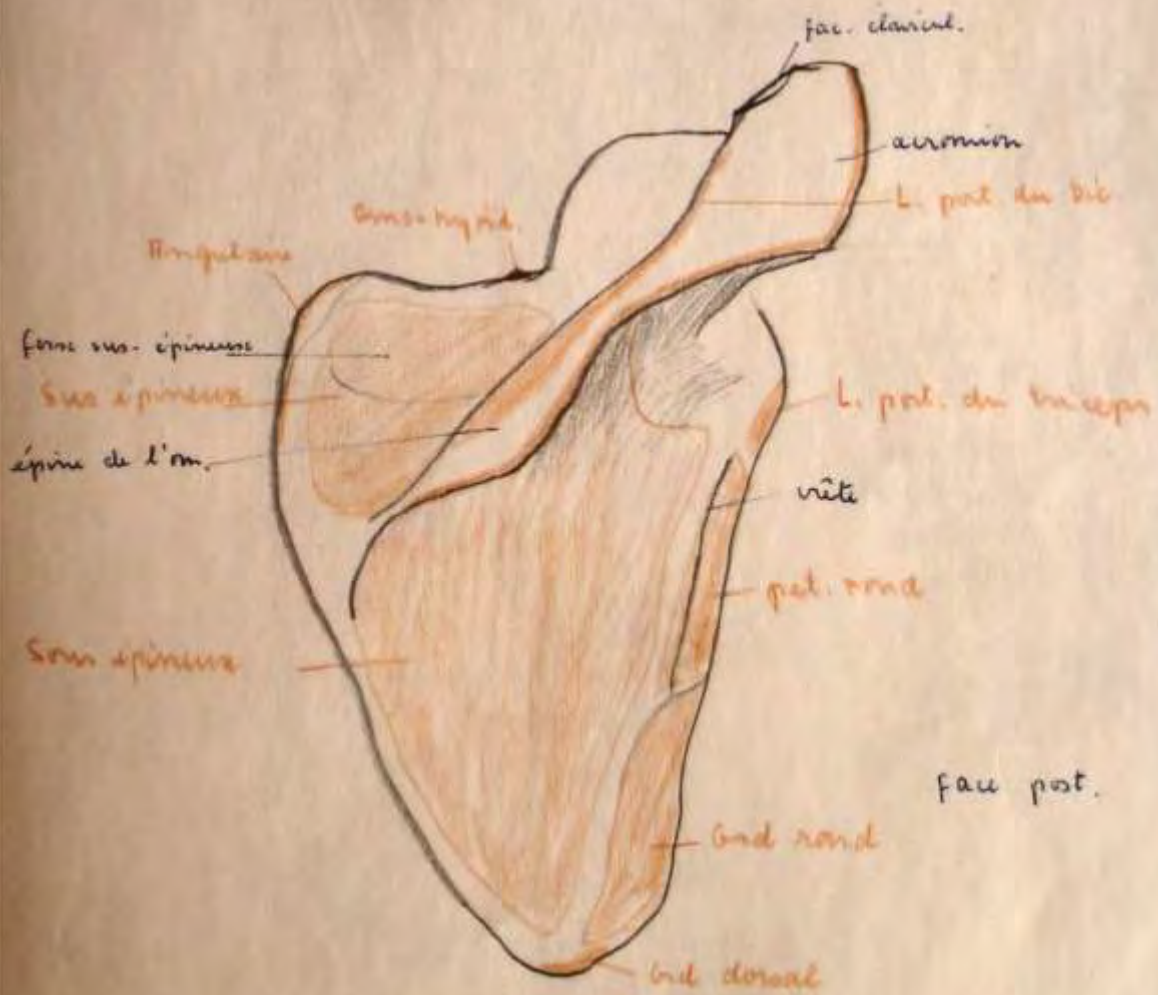

Humérus.



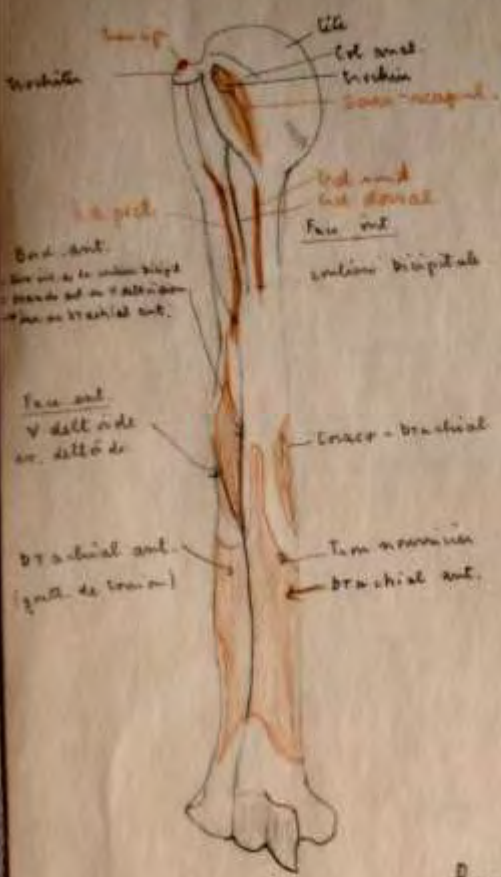

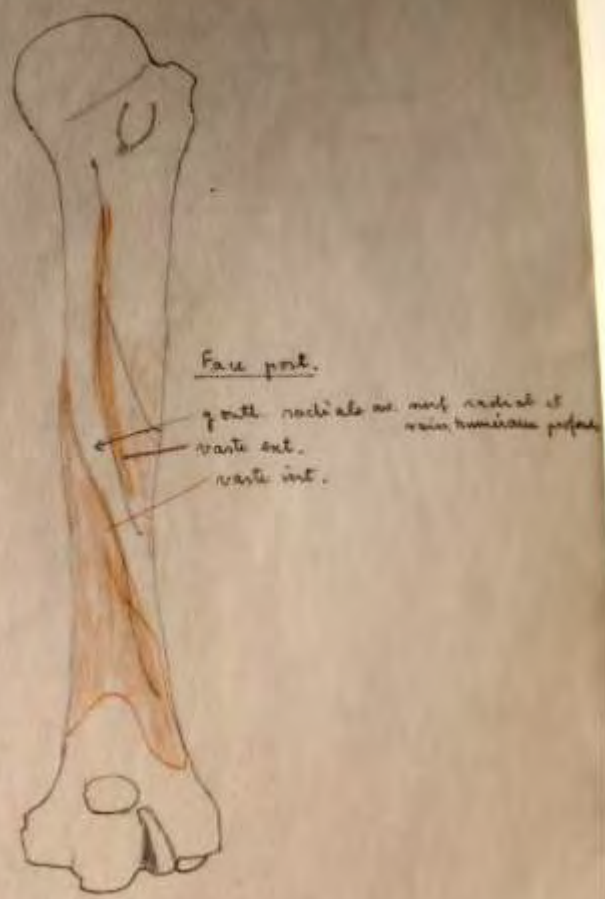

Radius



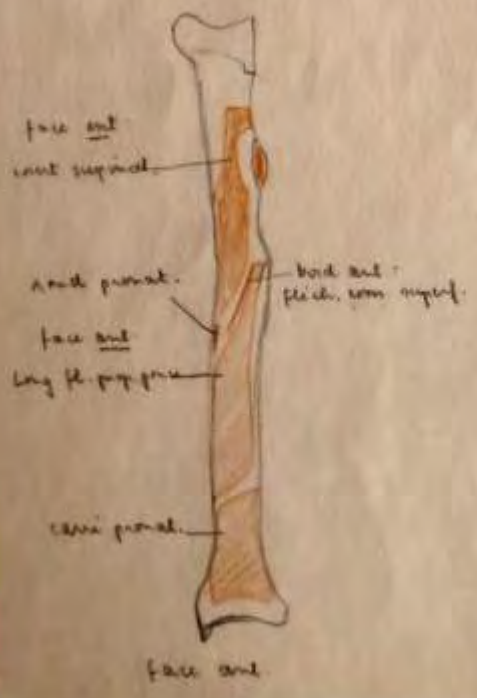

Cubitus (g anchie)



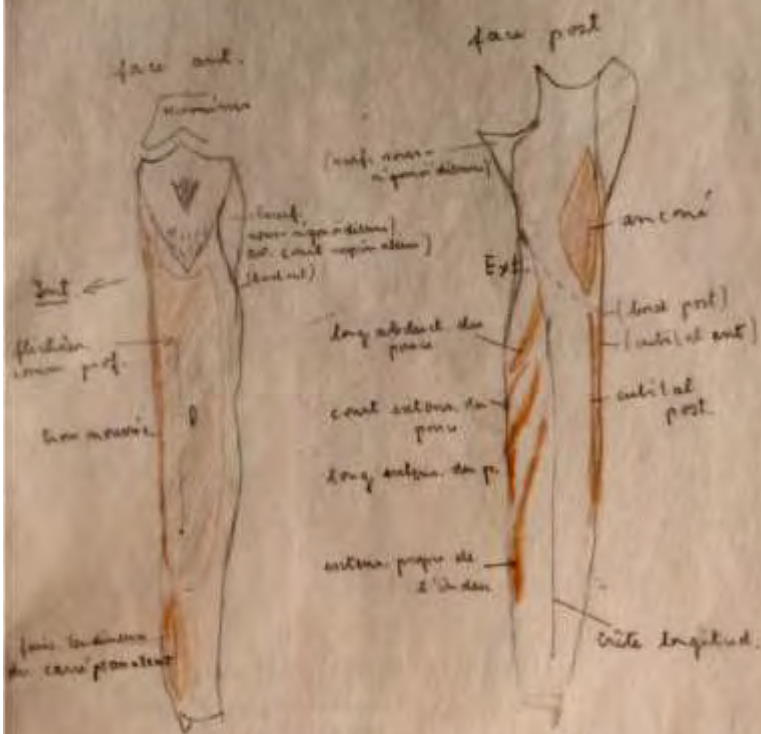

Cubitus droit

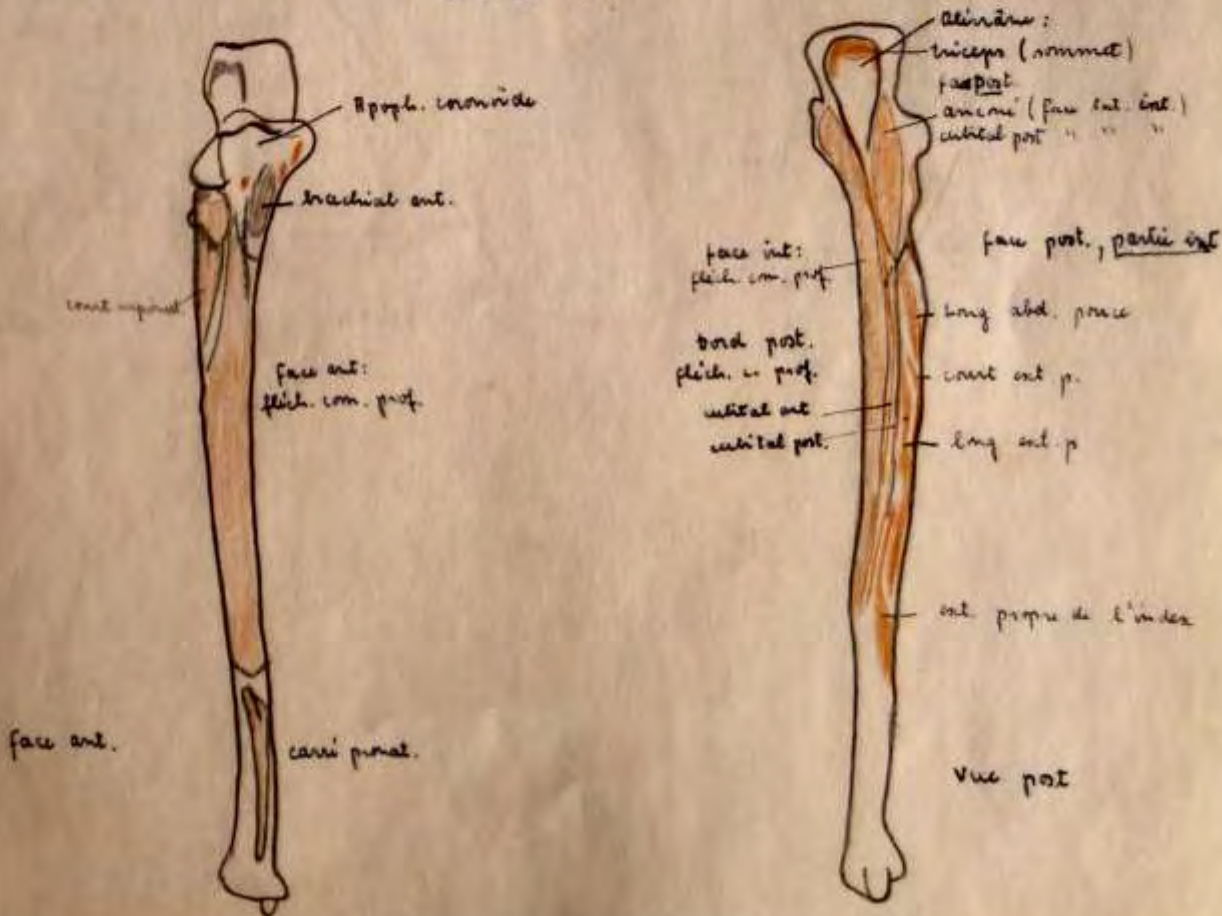

Os iliaque

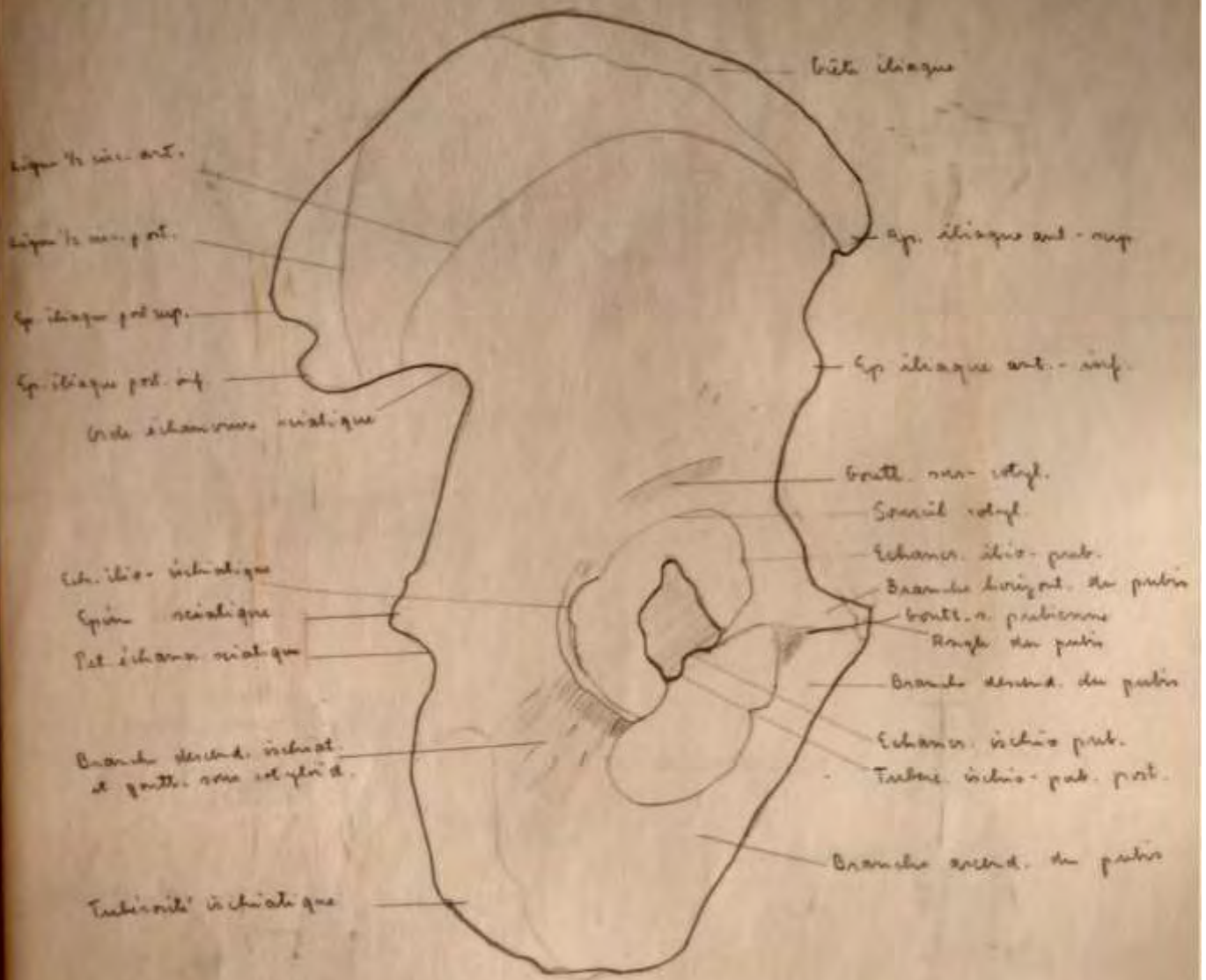

Fémur

Vue ant.



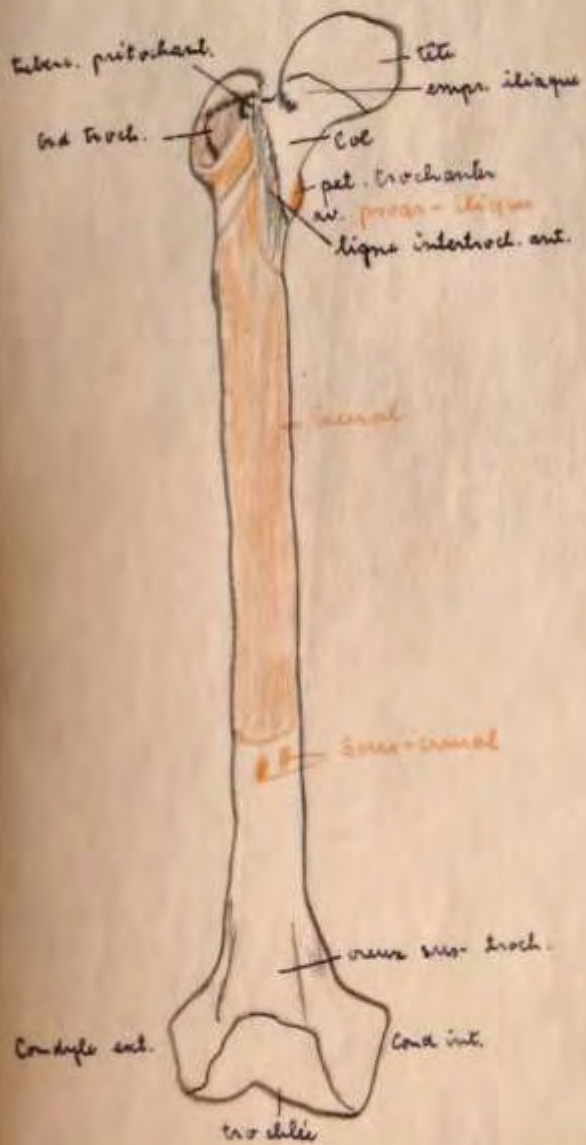

Vue post.



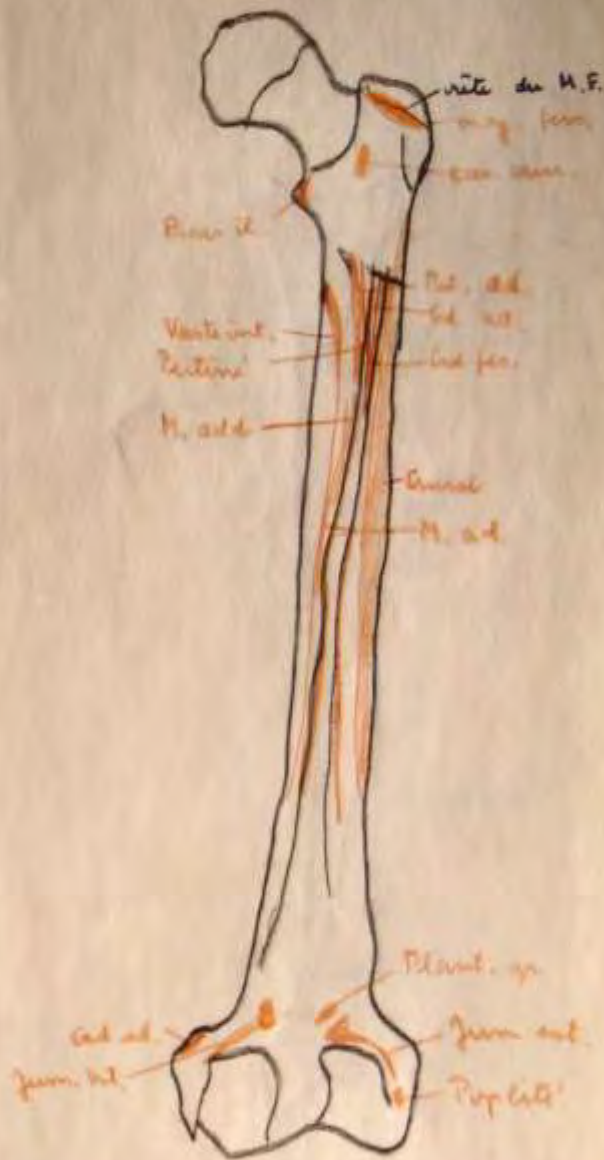

Tibia



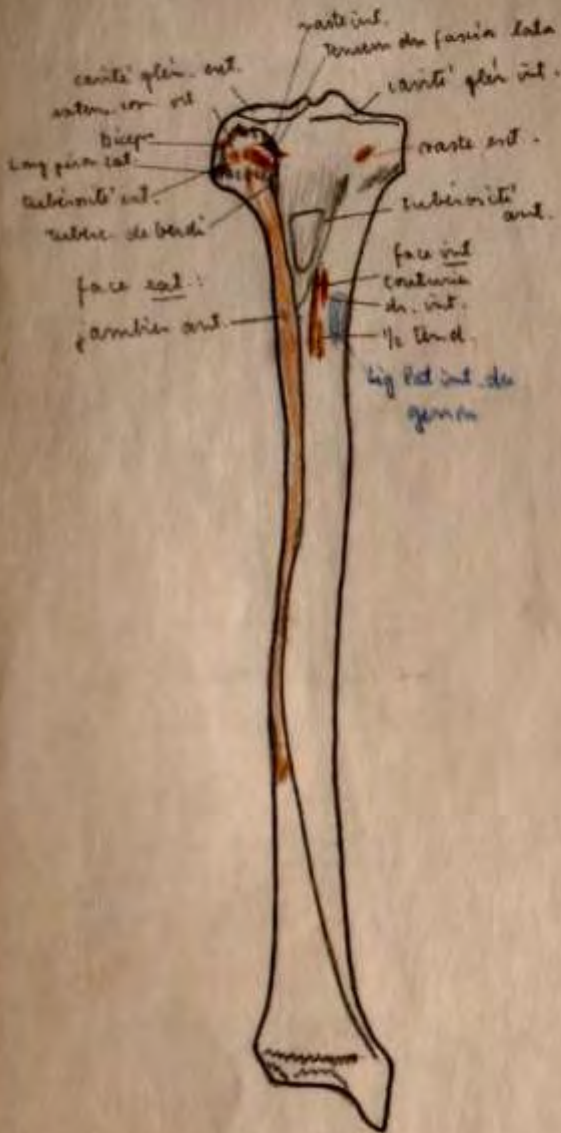

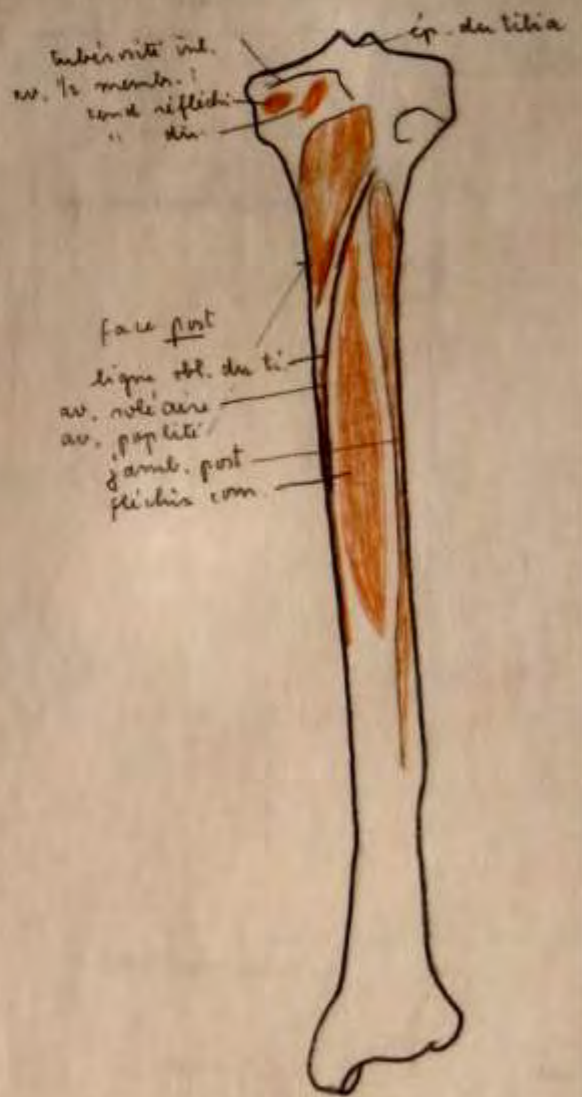

Péroné



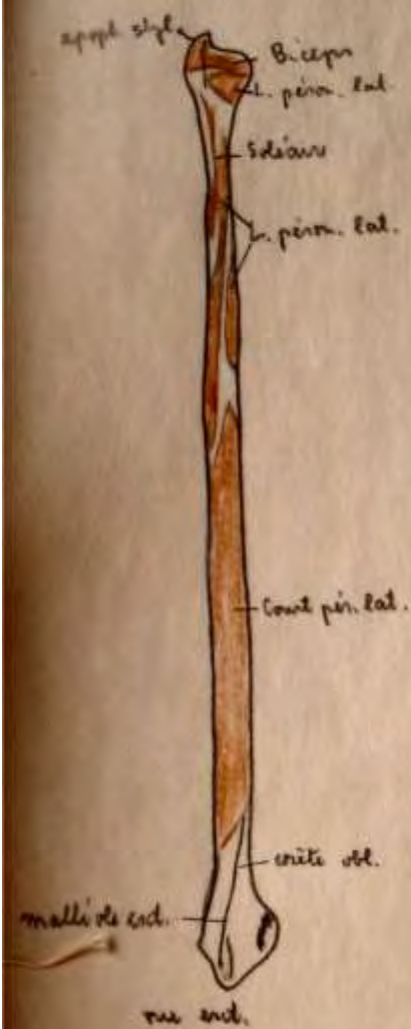

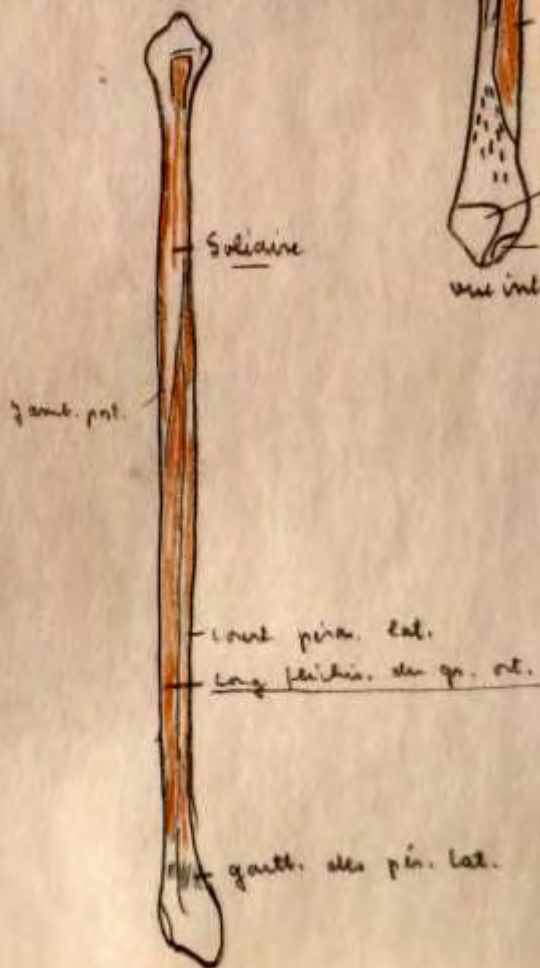

Pied

